

Transverse| Normal

FIG.1



Sigmoid|

FIG.2



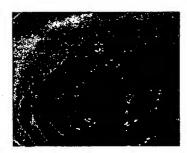

Transverse| Ulcerated mucosa

FIG.3



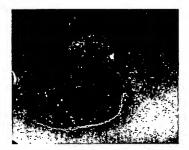

Descending | Normal

FIG.4



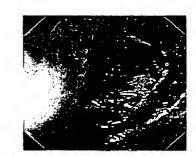

Transverse| Normal

FIG.5



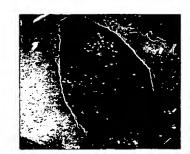

Transverse | Normal

FIG.6

BEST AVAILABLE COPY